A Rare Localisation of Myocardial Bridge: Case Report

Miyokardiyal Köprüleşmenin Nadir Bir Lokalizasyonu

Kemal KARAAĞAÇ,^a Özlem ARICAN ÖZLÜK,^a Fahriye VATANSEVER,^a Mustafa YILMAZ^a

^aClinic of Cardiology, Bursa İhtisas Training and Research Hospital, Bursa

Geliş Tarihi/*Received:* 21.01.2013 Kabul Tarihi/*Accepted:* 20.06.2013

Yazışma Adresi/Correspondence: Kemal KARAAĞAÇ Bursa İhtisas Training and Research Hospital, Clinic of Cardiology, Bursa, TÜRKİYE/TURKEY drkaraagac2001@gmail.com **ABSTRACT** The coronary arteries are normally localised subepicardially and are visible on the surface of the heart. Myocardial bridge is a band of heart muscle that lies on top of a coronary artery. Miyocardial bridge is one of the most common coronary abnormality, which is a benign condition and often asymptomatic. Almost all of myocardial bridges involve in the left anterior descending artery and they are very rarely seen in the other coronary arteries. We report a 38 years-old male patient presenting with stable angina pectoris and his angiography, that was demonstrated of myocardial bridge in the posterior descending branch of the right coronary artery, which cause angina pectoris.

Key Words: Myocardial bridging; angina pectoris; coronary vessels

ÖZET Koroner arterler normalde subepikardiyal yerleşimlidirler ve kalp yüzeyinde görünürler. Miyokardiyal köprüleşme koroner arter üzerinde bir kas bandının uzanmasıdır. Miyokardiyal köprüleşme en sık görülen koroner anormalliklerden biridir, selim bir durumdur ve sıklıkla asemptomatikdir. Hemen hemen tüm miyokardiyal köprüler sol ön inen koroner arterde görülür, diğer koroner arterlerde nadiren görülürler. Bu yazıda 38 yaşındaki erkek hastada angina pektoris nedeni olan sağ koroner arter arka inen daldaki miyokardiyal köprüyü sunduk.

Anahtar Kelimeler: Miyokardiyal köprüleşme; angina pektoris; koroner damarlar

Turkiye Klinikleri J Case Rep 2014;22(2):89-91

yocardial bridging occurs when a band of cardiac muscle overlies an intramural segment of a coronary artery, the intramural segment being referred to as a "tunneled" artery.¹ We presented a case of rare localization of myocardial bridge in the right coronary artery in a patient who was admitted with angina pectoris.

CASE REPORT

A 38-year-old man was admitted to our center with exertional chest pain for two weeks. Smoking is the only risk factor for coronary artery disease in our patient. Blood pressure was 140/80 mm Hg and pulse rate was 70 beats/minute. The physical examination was completely normal. Total cholesterol, low density lipoprotein (LDL), cardiac enzymes and troponin-T were also found to be normal. ST segment depression was noted in leads II, III, aVF, V3-V6 on elec-

Copyright ${\mathbb C}$ 2014 by Türkiye Klinikleri

Karaağaç ve ark.

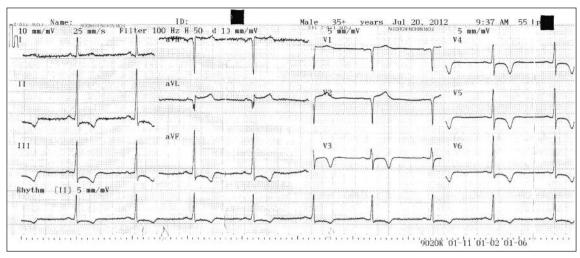

FIGURE 1: Initial 12-lead electrocardiogram. ST-depretion in Lead D2, D3, aVF, V2 through V6.

trocardiography (Figure 1). His echocardiogram showed normal wall motion. The patient underwent selective left and right coronary artery angiography. The left coronary angiography revealed free of critical lesion of the left main artery (LM), the left circumflex artery (LCx) and the left anterior descending (LAD) arteries. The right coronary angiography revealed the typical 'milking effect' for myocardial bridge in the right coronary artery (RCA), causing 95% stenosis during systole (Figure 2).

DISCUSSION

Myocardial bridge is usually a harmless pathology.² Myocardial bridge is generally confined to the mid LAD artery; it is less frequently located in the Cx artery, and is occasionally seen in the RCA.³ Myocardial bridges are generally expressed clinically in young adult men, in whom typical or atypical chest pain appears, induced by physical exercise and appearing at rest.⁴

Myocardial bridge have been considered to be a benign condition, but several recent studies have demonstrated that their clinical complications can be dangerous, including ischemia and acute coronary syndromes, coronary spasm, ventricular septal rupture, arrhythmias (including supraventricular tachycardia and ventricular tachycardia), exercise-induced atrioventricular conduction blocks, transient ventricular dysfunction and sudden death. 1,5-7 Therefore, the progno-

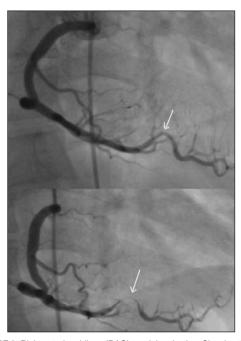

FIGURE 2: Right anterior oblique (RAO) caudal projection. Showing the typical 'milking effect' for myocardial bridge in right coronary artery (RCA), causing 95% stenosis (white arrow).

sis of patients with myocardial bridge is not benign as it was believed to be in the past.

Obviously, medical treatment should be the first and principal strategy. Beta blokers are the suggest treatment of musculer bridge.⁸ Interventions should be limited to patients with refractory angina despite medical therapy.⁹ In our case, medical treatment was decided.

Cardiology Karaağaç et al.

Consequently, clinical suspicion of a myocardial bridge should be considered in all cases of typical or atypical chest pain, particularly in young patients with a low probability of atherosclerosis who are free from traditional cardiovascular risk factors.

REFERENCES

- Bourassa MG, Butnaru A, Lespérance J, Tardif JC. Symptomatic myocardial bridges: overview of ischemic mechanisms and current diagnostic and treatment strategies. J Am Coll Cardiol 2003;41(3):351-9.
- Tayyar Ş, Ersoy İ, Altınbaş A. Myocardial bridges at posterolateral coronary artery: Case report. Turkiye Klinikleri J Cardiovasc Sci 2012;24(3):322-4.
- Ripa C, Melatini MC, Olivieri F, Antonicelli R. Myocardial bridging: A 'forgotten' cause of acute coronary syndrome - a case report. Int J Angiol 2007;16(3):115-8.
- Juilliére Y, Berder V, Suty-Selton C, Buffet P, Danchin N, Cherrier F. Isolated myocardial

- bridges with angiographic milking of the left anterior descending coronary artery: a long-term follow-up study. Am Heart J 1995;129(4):663-5.
- Kneale BJ, Stewart AJ, Coltart DJ. A case of myocardial bridging: evaluation using intracoronary ultrasound, Doppler flow measurement, and quantitative coronary angiography. Heart 1996;76(4):374-6.
- Berry JF, von Mering GO, Schmalfuss C, Hill JA, Kerensky RA. Systolic compression of the left anterior descending coronary artery: a case series, review of the literature, and therapeutic options including stenting. Catheter Cardiovasc Interv 2002;56(1):58-63.
- Möhlenkamp S, Hort W, Ge J, Erbel R. Update on myocardial bridging. Circulation 2002;106(20):2616-22.
- Schwarz ER, Klues HG, vom Dahl J, Klein I, Krebs W, Hanrath P. Functional, angiographic and intracoronary Doppler flow characteristics in symptomatic patients with myocardial bridging: effect of short-term intravenous betablocker medication. J Am Coll Cardiol 1996;27(7):1637-45.
- Haager PK, Schwarz ER, vom Dahl J, Klues HG, Reffelmann T, Hanrath P. Long term angiographic and clinical follow up in patients with stent implantation for symptomatic myocardial bridging. Heart 2000;84(4):403-8.