Ellis-Van Creveld Syndrome: Radiological Findings of a Case and Review of the Literature

Ellis-Van Creveld Sendromu: Bir Olgunun Radyolojik Bulguları ve Literatürün Gözden Geçirilmesi

ABSTRACT Ellis-Van Creveld syndrome is a rare autosomal recessive genetic disorder with an incidence of 7/1 000 000 in general population. The syndrome includes many anomalies like postaxial polydactyly of both hands, bell-shaped thorax with hypoplastic lungs, multiple cardiac malformations, short limb dwarfism, gingival malformations and hypoplastic nails. Polydactyly, where distal and middle phalanges are affected more than the proximal ones, is always present. Ellis-Van Creveld syndrome should be included in the differential diagnosis of skeletal dysplasia and dwarfism cases with cardiac malformations. There are a limited number of cases reported in literature and almost none are basicly focused on the radiological findings which are in fact the key to the diagnosis. In this manuscript we aimed to review the clinical and roentgenographic findings of this rare syndrome by presenting a case.

Key Words: Ellis-Van Creveld syndrome; dwarfism; polydactyly; radiography

ÖZET Ellis-Van Creveld Sendromu genel populasyonda 7/1 000 000 oranında görülen nadir bir otozomal resesif genetik hastalıktır. Sendrom postaksiyel polidaktili, konjenital kalp defekti, kısa kollu dwarfizm, hipoplastik akciğer ve çan şeklinde toraks, malforme dişler, hipoplastik tırnaklar gibi birçok anomaliyi içerir. Distal ve orta falanksların proksimal falankslardan daha çok etkilendiği polidaktili her zaman mevcuttur. Ellis-Van Creveld Sendromu, kardiyak anomalilerin de eşlik ettiği dwarfizm ve iskelet displazisi olgularında ayırıcı tanıya dahil edilmelidir. Literatürde sınırlı sayıda bildirilmiş Ellis-Van Creveld Sendromu olgusu olmakla birlikte bu sunumların hemen hiçbiri tanıda çok önemli olan radyolojik bulgulara odaklanmamıştır. Bu çalışmada bir olgu nedeni ile sendromun radyolojik ve klinik bulgularını gözden geçirmek amaçlanmıştır.

Anahtar Kelimeler: Ellis-Van Creveld sendromu; cücelik; polidaktili; radyografi

Turkiye Klinikleri J Case Rep 2015;23(4):431-5

Ellis-Van Creveld (EVC) syndrome which is also known as 'chondroectodermal dysplasia' is a rare genetic disorder with four major characteristics: chondrodysplasia, polydactyly, ectodermal dysplasia and congenital heart defects.^{1,2} It was first described by Richard W.B. Ellis of Edinburgh and Simon van Creveld of Amsderdam in 1940. Its incidence in general population is low: 7/1 000 000, however the incidence may be higher in small, closed societies with marriages between relatives like the American Amish society.³ There seems to be no sexual predilection but a 30% rate of parental consanguinity is reported.^{4,5} The prognosis of the disease depends on the severity of the cardiac and respiratory problems.^{6,7}

Ayşe Seçil EKŞİOĞLU,^a Utku Arman ÖRÜN,^b Selmin KARADEMİR^b

Clinics of ^aRadiology, ^bPediatric Cardiology, Dr. Sami Ulus Maternity and Child Health and Diseases Training and Research Hospital, Ankara

Geliş Tarihi/*Received:* 11.12.2013 Kabul Tarihi/*Accepted:* 22.11.2014

Presented as a poster presentation in 34th National Radiology Congress, November 6-10, 2012; Antalya

Yazışma Adresi/*Correspondence:* Ayşe Seçil EKŞİOĞLU Dr. Sami Ulus Maternity and Child Health and Diseases Training and Research Hospital, Clinic of Radiology, Ankara, TÜRKİYE/TURKEY yucelsecil@yahoo.com

doi: 10.5336/caserep.2013-38395

Copyright © 2015 by Türkiye Klinikleri

Two adjacent genes called EVC and EVC2 which were identified on chromosome 4 in the year 2000 and 2002, are considered to be responsible for the development of the disorder.^{8,9} However no mutations can be identified in either gene in 31% of the cases and more genetic research is needed to find out possibly further genetic heterogeneity.⁹ Therefore practically the diagnosis of EVC syndrome is generally based on clinical grounds supported by radiological evaluation.

There are a limited number of cases reported in literature and almost none are basicly focused on the radiological findings which are in fact the key to the diagnosis. Here we represent the radiological findings of a case with typical phenotypical appearance of EVC sydrome.

CASE REPORT

A 29 day-old female new-born was presented to our radiology department for a bone survey. She had been born term via normal vaginal delivery with a birth weight of 2460 g. She was the 3rd child from the 3rd pregnancy of 32 year-old mother. She was hospitalized right after delivery secondary to meconium aspiration and multiple congenital anomalies. She had two older siblings with no congenital abnormalities. Her parents were related as first degree coisins.

Patient's medical history revealed that she had a prenatal sonogram depicting polydactyly, short extremities and macrosefalia at 29th week. TORCH markers of the mother came out negative at the time.

On physical examination she was found to have bilateral postaxial polydactyly of the hands, short upper extremities with short fingers showing overriding. In both feet clinodactyly was present. Nail hypoplasia was noted in the upper and lower extremities. She had micrognatia, retrognatia, macrocephaly, megalocornea, a flat nasal bridge and a short bell-shaped thorax. A first degree cardiac murmur was also noticed as one of the initial physical exam findings. Oral examination revealed gingival malformation. Initial routine blood investigations were unremarkable and thyroid function tests were within normal limits. Echocardiography (ECHO) revealed single atrioventricular (AV) leaflet, single atrium, complete AV septal defect, ventriculoseptal defect (VSD) and patent ductus arteriosus (PDA). Abdominal and cranial sonographic findings were normal.

Bone survey graphies consisting of X-rays of the skull, entire spine, chest, pelvis, bilateral upper and lower extremities were obtained. Cranial radiograms revealed frontal bossing and micrognatia (Figure 1a, b). There was postaxial polydactyly of both hands with short distal and middle phalanges compared to the proximal ones. Carpal development was delayed. Shortening and thickening was

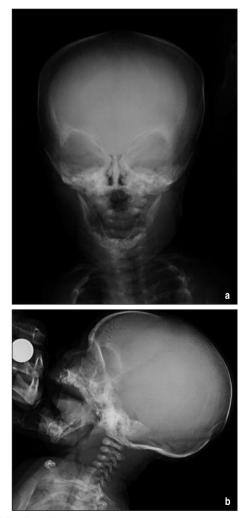

FIGURE 1: Frontal bossing and micrognatia is seen in anterior-posterior (a) and lateral cranial (b) radiograms.

noted in the long bones of the upper extremities with dislocation of the radial heads secondary to the shortening of ulnae (Figure 2a, b). Pelvic radiograms depicted square shaped iliac bones with reduced horizontal dimension and horizontal acetabulum with medial spurs (trident acetabulum). In the lower extremities all long bones were short and thick, being most prominent in fibula than tibia (Figure 3). Though not typical chest Xray revealed a narrow thorax resembling a bellshaped thorax with short ribs and cardiomegaly (Figure 4).

This study is in accordance with the ethical standards of the World Medical Association (Declaration of Helsinki). Informed consent was taken from the parents of the patient.

In our case, presence of most of the classical clinical and radiological features were strongly suggestive of EVC. The family was given genetic consultation and the patient was scheduled for follow-up.

DISCUSSION

EVC syndrome is a rare chondroectodermal dysplasia with autosomal recessive inheritance. Family history can include other affected family members or marriage between relatives. In our case, parents

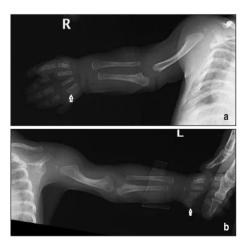

FIGURE 2: X-rays of upper extremities reveal bilateral (**a**. right; **b**. left) postaxial polydactyly with shortening of distal and middle phalanges as compared to proximal ones. Bifid metacarpals due to fusion of fifth and sixth metacarpal bones are noted (arrows). Similarly shortening of the long bones are more prominent in bilateral radii and ulnae than humeri. Dislocation of the radial heads is seen secondary to the shortening of ulnae.

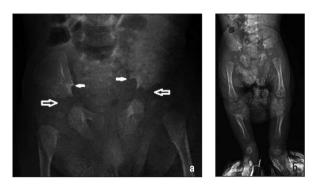

FIGURE 3: a) Bilateral short iliac wings and horizontal acetabulum (big arrows) with medial spurs (small arrows) -trident acetabuli- are seen in pelvis. b) X-ray of the lower extremities show short and thick long bones, being more prominent in fibula and tibia. The superimposed opacities are artefacts from unremoved diaper.

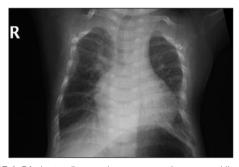

FIGURE 4: PA chest radiogram shows a narrow thorax resembling a bellshaped thorax with short thick ribs, underdeveloped lungs and an enlarged heart. PA: Posteroaxial.

were first degree coisins. 50-60% of the patients have congenital cardiac malformations, most frequently a single atrium or a atrioventricular (AV) defect, and the prognosis depends on the severity of cardiac defects along with respiratory insufficiency.¹⁰ Our patients also received oxygen treatment and respiratory support after birth for a combination of meconium aspiration and underdeveloped lungs. She had multiple cardiac defects including single atrium and atrioventricular septal defect (AVSD) depicted by ECHO.

The definitive diagnosis of EVC can lately be made by depicting EVC gene (EVC and EVC2) defects by molecular diagnostic methods. Thomson et al. reported that they have not identified mutations in either gene in 31% of cases in their study group of 65 affected individuals.⁹ Therefore it seems that more research is needed on genetical grounds and meanwhile the diagnosis of EVC syndrome is practically based on clinical and radiological findings.

Radiological findings of EVC syndrome are typical. Polydactyly is always present and is seen as postaxial hexadactyly of the hands, and in 10% of the cases the feet.³⁸ Polydactyly is seen as a sixth finger at the ulnar side of the hands and may be in the form of extra soft tissue without cartilage, joint or tendon; or a complete formation of a digit with its own metacarpal and complete soft tissue.¹¹ There may be bifid metacarpals or carpal fusion. Bone age is delayed.¹²

Tubular bones and particularly the distal and middle segments of the limbs are more prominently affected by chondrodystrophy which is one of the major components of EVC syndrome. This results in acromesomelia (shortening of the extremities; particularly striking in the distal portions) and a disproportionate dwarfism is seen symmetrically affecting the forearms, fingers of the upper extremity, lower legs and toes of the lower extremity. Shortening of the distal and middle phalanges more than the proximal phalanges results in square shaped hands.^{10,13}

Bell-shaped short and narrow chest can be seen on chest X-ray secondary to short poorly developed ribs, and underdeveloped lungs are present. A pectus carinatum may be present and the heart is usually enlarged. Bilateral short iliac wings, small siatic notches and trident acetabula (horizontal acetabula with medial and lateral 'spurs') are noted on pelvic radiograms.¹⁴

Our case shows almost all of these typical radiologic findings described (Figures 1-4). Valgus deformity of the knees, lumbar lordosis or kyhphosis can occasionally be seen on roentgenograms.

As EVC is a chondroectodermal dysplasia not only bone and cartilage but also other tissues derived from ectoderm such as nails, hair and teeth are affected resulting in malformed and missing teeth, hypoplastic nails, thin and sparse hair. Urinary tract anomalies, strabismus, congenital cataracts, cryptorchidism, and epi- and hypospadias are some other uncommon anomalies that can be seen in EVC syndrome.¹⁵

Short limb polydactyly syndrome type III (SLP Type III-VermaNaumoff syndrome) is considered in the prenatal differential diagnosis of EVC syndrome and is characterized by hypoplastic thorax due to short ribs, short limbs, frequent polydactyly and visceral abnormalities.7 Postnatally the essential differential diagnosis includes Weyers acrofacial dysostosis, Jeune syndrome (asphyxiating thoracic dysplasia), and McKusick-Kaufman syndrome.^{3,7,15} Weyers syndrome is a autosomal dominant genetic disease and the heterozygotous manifestation of the EVC gene. Postaxial polydactyly and oral manifestations are common with EVC syndrome however disproportionate dwarfism, thoracic dysplasia and cardiac defects are only seen in EVC syndrome. Unlike EVC syndrome the polydactyly in Jeune syndrome is not symmetrical. The narrow, long appearance of the chest and respiratory distress decreases as the child grows. Additionally these patients develop renal insufficiency in early adulthood. Ectodermal dysplasia and cardiac malformations are suggestive of EVC. Postaxial polydactyly and congenital cardiac defects are common findings in McKusick-Kaufman syndrome and EVC, but in McKusick-Kaufman syndrome hydrometrocolpos is seen in girls.^{7,10}

There is no definite cure for this rare genetic disease. Treatment of EVC is usually symptomatic and a multidisciplinary approach including Pulmonologist, Cardiologist, Orthopedist, Physchiatrist, Plastic surgeon and Dentist is needed. Early treatment can prevent various orthopedic and dental complications. However, a high mortality rate is reported in early life due to cardiopulmonary insufficiency.^{7,15}

In conclusion EVC syndrome is a rare autosomal dominant disorder which can be diagnosed based on clinical grounds supported by radiological evaluation. There are a limited number of case reports in the literature, mostly focused on clinical aspects rather than radiological findings. Some of the reported clinical and radiological features are constant, but some may be variable in different patients. Pediatric radiologists should be familiar with the roentgenographic findings in EVC syndrome which are of major importance for the diagnosis and differentiation of the disease.

REFERENCES

- Sasalawad SS, Hugar SM, Poonacha KS, Mallikarjuna R. Ellis-van Creveld syndrome. BMJ Case Rep 2013; 9 pii: bcr2013009463.
- Mehndiratta S, Tyagi A, Devgan V. Ellis-van Creveld syndrome: report of two cases. World J Pediatr 2011;7(4):368-70.
- Kamal R, Dahiya P, Kaur S, Bhardwaj R, Chaudhary K. Ellis-van Creveld syndrome: A rare clinical entity. J Oral Maxillofac Pathol 2013;17(1):132-5.
- Shilpy S, Nikhil M, Samir D. Ellis-Van Creveld syndrome. J Indian Soc Pedod Prev Dent 2007;25 Suppl:S5-7.
- Atasu M, Biren S. Ellis-van Creveld syndrome: dental, clinical, genetics, and dermatoglyphic finding of a case. J Clin Paediatr Dent 2000; 24(2):141-5.
- da Silva EO, Janovitz D, de Albuquerque SC. Ellis-van Creveld syndrome: report of 15 cases in an inbred kindred. J Med Genet 1980;17(5):349-56.

- Çelik Ü, Kale Y, Kavurt AS, Ulubaş D, Özcan B, Yücel H, et al. [Ellis Van Creveld Syndrome: A case report]. Yeni Tıp Dergisi 2013;30(Suppl 1):67-8.
- Ruiz-Perez VL, Tompson SW, Blair HJ, Espinoza-Valdez C, Lapunzina P, Silva EO, et al. Mutations in two nonhomologous genes in a head-to-head configuration cause Ellisvan Creveld syndrome. Am J Hum Genet 2003;72(3):728-32.
- Tompson SW, Ruiz-Perez VL, Blair HJ, Barton S, Navarro V, Robson JL, et al. Sequencing EVC and EVC2 identifies mutations in two-thirds of Ellis-van Creveld syndrome patients. Hum Genet 2007;120(5): 663-70.
- Kundaragi NG, Taori K, Kumawat R, Rathod J, Sawant AE. Ellis van creveld syndrome with synpolydactyly, an antenatal diagnosis with postnatal correlation. J Clin Imaging Sci 2011;1:59.

- McAlister WH, Herman TE. Osteochondrodysplasias, dysostoses, chromosomal aberrations, mucopolysaccharidoses, and mucolipidoses. In: Resnick D, Kransdorf MJ. Bone and Joint Imaging. 3rd ed. Philadelphia: Elsevier; 2005. p.1303.
- Sergi C, Voigtländer T, Zoubaa S, Hentze S, Meyberg-Solomeyer G, Troeger J, et al. Ellisvan Creveld syndrome: a generalized dysplasia of enchondral ossification. Pediatr Radiol 2001;31(4):289-93.
- 13. Haque F, Ahmad SA. Ellis Van Creveld syndrome. Indian Pediatr 2004;41(8):867-8.
- Donnelly LF. Chapter 7. Musculoskeletal. In: Pediatric Imaging: The Fundamentals. 1st ed. Philadelphia: Elsevier; 2011. p.187.
- Das D, Das G, Mahapatra TK, Biswas J. Ellis van Creveld syndrome with unusual association of essential infantile esotropia. Oman J Ophthalmol 2010;3(1):23-5.