Ezgi ÜNLÜ,^a Bengü Nisa AKAY,^b Aylin OKÇU HEPER^c

^aClinic of Dermatology, Zekai Tahir Burak Women's Health Training and Research Hospital, Departments of ^bDermatology, ^cPathology, Ankara University Faculty of Medicine, Ankara

Geliş Tarihi/*Received:* 03.04.2013 Kabul Tarihi/*Accepted:* 28.12.2013

This case report was presented as a poster at the XXIVth National Dermatology Congress, 9-13 October 2012, Gaziantep, Turkey.

Yazışma Adresi/*Correspondence:* Ezgi ÜNLÜ Zekai Tahir Burak Women's Health Training and Research Hospital, Clinic of Dermatology, Ankara, TÜRKİYE/TURKEY drezgiyalcin@yahoo.com

doi: 10.5336/caserep.2013-35578

Copyright © 2015 by Türkiye Klinikleri

A Case of Adult Onset Classical Type of Nevus Lipomatosus Cutaneous Superficialis

Geç Başlangıçlı Klasik Tip Nevüs Lipomatozis Kutanöz Süperfisiyalis Olgusu

ABSTRACT Nevus lipomatosus cutaneous superficialis is a rare malformation characterized by the presence of ectopic adipocytes in the dermis. Two types of it have been described. The classical type, firstly reported by Hoffman and Zurhelle, is presented with multiple, unilateral, soft, non-tender, pedinculated, skin colored or yellowish papules, plaques and nodules with smooth or cerebriform surface. The lesions are usually congenital or appear in the first two decades of life. The main location of the classical type is pelvic girdle. Solitary type of nevus lipomatosus cutaneous superficialis usually occurs as a single nodular lesion after the age of 20 and typical localization has not been described. We report the case of a 46-year-old female with classical type of nevus lipomatosus cutaneous superficialis on the right lumbar region that developed five years ago.

Key Words: Adipocytes; nevus

ÖZET Nevüs lipomatozis kutanöz superfisiyalis, dermisde ektopik adipositlerin varlığı ile karakterize nadir rastlanılan bir malformasyondur. İki tipi tanımlanmıştır. İlk olarak Hoffman ve Zurhelle tarafından tanımlanan klasik tip çok sayıda, unilateral yerleşimli, yumuşak, ağrısız, pedinküllü, deri renginde ya da sarımsı renkte düzgün veya serebriform yüzeyli olabilen papül, plak ya da nodüllerle karakterizedir. Lezyonlar genellikle doğumda veya ilk iki dekad içerisinde ortaya çıkar. Klasik tipin esas lokalizasyonu pelvik alandır. Soliter tip, 20 yaşından sonra nodül şeklinde ortaya çıkar ve tipik bir lokalizasyon tanımlanmamıştır. Sağ lomber bölgede, 5 yıl önce klasik tip nevüs lipomatozis kutanöz superfisiyalis ortaya çıkan 46 yaşında kadın olguyu sunuyoruz.

Anahtar Kelimeler: Adipositler; nevüs

Turkiye Klinikleri J Case Rep 2015;23(1):52-4

Provide the adult of the classical type of NLCS with adult onset.

CASE REPORT

A 46-year-old female presented with a large lesion on the right side of her back since the age of 41. The lesion was asymptomatic but had progresively increased in size during the last six months. She was in good health. Her family history was unremarkable.

Physical examination showed nontender, soft, skin-colored multiple nodules on the right lumbar area (Figure 1). Their surfaces were smooth. No cafe-au-lait macules, axillary freckling and neurologic abnormality were observed. Routine laboratory examination was normal.

An insicional skin biopsy specimen showed mature adipose tissue interposed with bundles of collagen in the reticular dermis (Figure 2). Histopathological findings were consistent with the diagnosis of NLCS. The patient was refered to the plastic surgery department for complete surgical excision.

DISCUSSION

NLCS is a rare idiopathic skin malformation characterized by dermal deposition of mature adipose

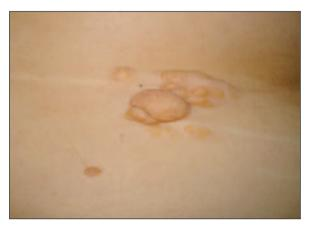

FIGURE 1: Soft, skin-colored multiple nodules on the right lumbar area.

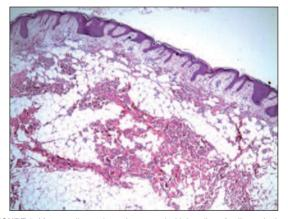

FIGURE 2: Mature adipose tissue interposed with bundles of collagen in the reticular dermis (H&EX40).

tissue. The classisal (multiple) type of NLCS was first described by Hoffman and Zurhelle in 1921.¹ It occurs as a skin-colored or vellowish, nontender, soft, sessile or pedinculated papules, plaques or noduls with smooth or cerebriform surface.³ The lesions are usually unilateral, linear or zosteriform in distribution.⁴ The common predilection is the pelvic girdle area especially buttocks, lower back and upper part of the posterior thighs.⁵ The classical type of NLCS on face, nose, pinna and abdominal area have been reported.^{4,6} Sexual or familial predisposition have not been described.⁵ The classical NLCS occurs at birth or within the first two decades of life. Adult onset of classical NLCS as seen in our case has been reported very rarely.^{4,7,8} In contrast the solitary form usually develops later in life and occurs as a single nodul with a predilection of head and neck area.^{3,9,10}

NLCS is mostly asymptomatic, however ulceration with foul smelling and discharge of the lesion have been rarely reported.^{3,4} The reason of the ulceration is thought to be due to external trauma or ischemia of dermal blood vessels depending on ectopic adipose tissue compression.⁷ Abnormalities associated with NLCS have not been reported; but sporadic cases with coexistent pigmentary disorders such as cafe-au-lait macules, leukodermic spots, hypertricosis and commedo-like lesions on the surface of NLCS have been described.^{4,7,11-13}

Histopathologically, the presence of ectopic mature adipocytes among the collagen bundles and subpapillary plexus are observed in the dermis.³ In some cases, abnormal folliculosebaceous structures such as sebaceous trichofolliculoma, folliculosebaceous cystic hamartoma, dermoid cysts and epidermal changes like acanthosis, increased basal pigmentation, basket weave hyperkeratosis and focal elongation have been reported.¹⁴⁻¹⁶ Etiopathogenesis of NLCS has not been understood yet. Hoffman and Zurhelle suggested that it might be caused by adipose metaplasia due to degenerative differantiation in dermal collagen and elastic tissue. Other theories include focal heterotopic development of adipose tissue and preadipose tissue derived from dermal blood cells.^{12,17} Only one cytogenetic study that showed 2p24 deletion was reported.¹⁸ Further studies are needed to determine the role of genetic in the development of NLCS.

Treatment of NLCS is only needed for cosmetic problems. Surgical excision is the most preferred therapy with a low recurrence rate. Surgical excision of multiple type of NLCS usually requires skin graft that cause unsatisfying cosmetic results. CO₂ laser treatment has been reported as a successful alternative therapy of multiple NLCS.¹⁹ In 2012, a case of multiple NLCS treated with CO₂ laser therapy was reported with a recurrence after a few months of treatment. The authors suggested that staged excision was an effective therapy with better cosmetic results and no recurrence.²⁰ In conclusion, we present a case of classical but adult onset form of NLCS on the flank which has been reported rarely up to date.

REFERENCES

- Köse O, Baloğlu H. [Nevus lipomatosus superficialis (two cases)]. Turkiye Klinikleri J Dermatol 1997;7(3):208-10.
- Jones EW, Marks R, Pongsehirun D. Naevus superficialis lipomatosus. A clinicopathological report of twenty cases. Br J Dermatol 1975;93(2):121-33.
- 3. Yap FB. Nevus lipomatosus superficialis. Singapore Med J 2009;50(5):e161-2.
- Ghosh SK, Bandyopadhyay D, Jamadar NS. Nevus lipomatosus cutaneous superficialis: An unusual presentation. Dermatol Online J 2010;16(7):12.
- Uncu S, Bahadır S, Yaylı S, Alpay K, Aykanat D, Çobanoğlu U. [Nevus lipomatosis superficialis: a case report]. Turkiye Klinikleri J Dermatol 2005;15(1):31-3.
- Sáez Rodríguez M, Rodríguez-Martin M, Carnerero A, Sidro M, Rodríguez F, Cabrera R, et al. Naevus lipomatosus cutaneous superficialis on the nose. J Eur Acad Dermatol Venereol 2005;19(6):751-2.
- Dhar S, Kumar B, Kaur I. Naevus lipomatosus superficialis of Hoffman and Zurhelle. Indian J Dermatol Venerol Leprol 1994;60(1):39-40.

- Gutiérrez-González E, Montero I, Sánchez-Aguilar D, Ginarte M, Toribio J. Adult-onset verrucous nevus lipomatosus cutaneous superficialis. Int J Dermatol 2014;53(1):e69-71.
- Weitzner S. Solitary nevus lipomatosus cutaneus superficialis of scalp. Arch Dermatol 1968;97(5):540-2.
- Park HJ, Park CJ, Yi JY, Kim TY, Kim CW. Nevus lipomatosus superficialis on the face. Int J Dermatol 1997;36(6):435-7.
- Pierini DO, Abulafia J, Lebedinsky J. [Nevus lipomatosus superficialis (Hoffman-Zurhelle)]. Arch Argent Dermatol 1970;20(1): 33-8.
- Robinson HM, Ellis FA. Naevus lipomatosus subepidermalis superficialis cutis. Arch Dermatol 1937;35(3):485-8.
- Finley AG, Musso LA. Naevus lipomatosus cutaneus superficialis (Hoffman-Zurhelle). Br J Dermatol 1972;87(6):557-64.
- Goucha S, Khaled A, Zéglaoui F, Rammeh S, Zermani R, Fazaa B. Nevus lipomatosus cutaneous superficialis: Report of eight cases. Dermatol Ther (Heidelb) 2011;1(2):25-30.

- Brasanac D, Boricic I. Giant nevus lipomatosus superficialis with multiple folliculosebaceous cystic hamartomas and dermoid cysts. J Eur Acad Dermatol Venereol 2005;19(1):84-6.
- Bancalari E, Martínez-Sánchez D, Tardío JC. Nevus lipomatosus superficialis with a folliculosebaceous component: report of 2 cases. Patholog Res Int 2011;2011:105973.
- Holtz KH. [Histology of naevus lipomatodes cutaneous superficialis (Hoffmann-Zurelle)]. Arch Klin Exp Dermatol 1955;199(3):275-86.
- Cardot-Leccia N, Italiano A, Monteil MC, Basc E, Perrin C, Pedeutour F. Naevus lipomatosus superficialis: a case report with a 2p24 deletion. Br J Dermatol 2007;156(2):380-1.
- Fatah S, Ellis R, Seukeran DC, Carmichael AJ. Successful CO2 laser treatment of naevus lipomatosus cutaneous superficialis. Clin Exp Dermatol 2010;35(5):559-60.
- Kim YJ, Choi JH, Kim H, Nam SH, Choi YW. Recurrence of Nevus Lipomatosus Cutaneous Superficialis after CO(2) Laser Treatment. Arch Plast Surg 2012;39(6):671-3.